H&N General Surgical Pathology Slide Seminar 1

Case 7

Male 60y

Large scalp tumour



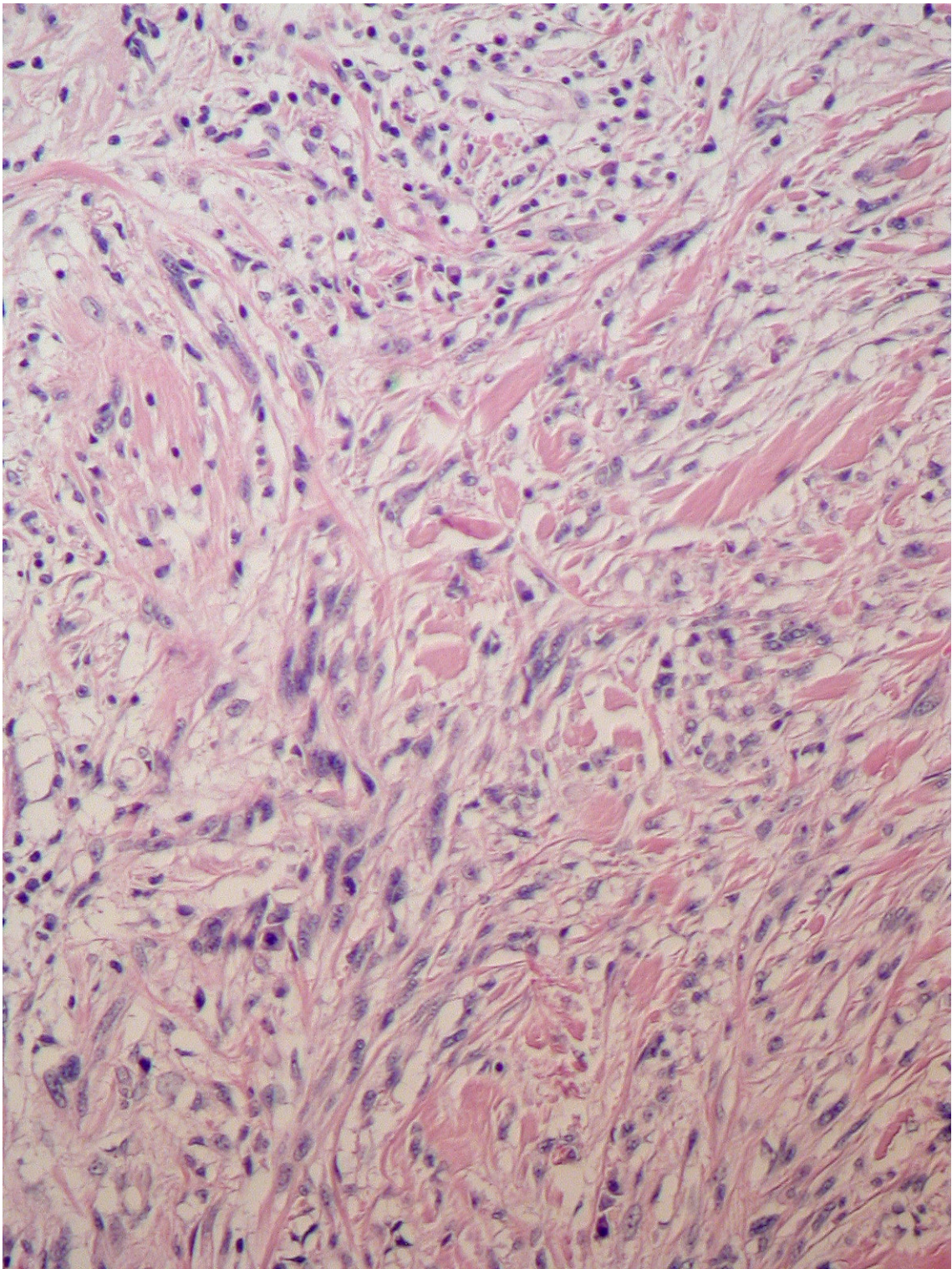

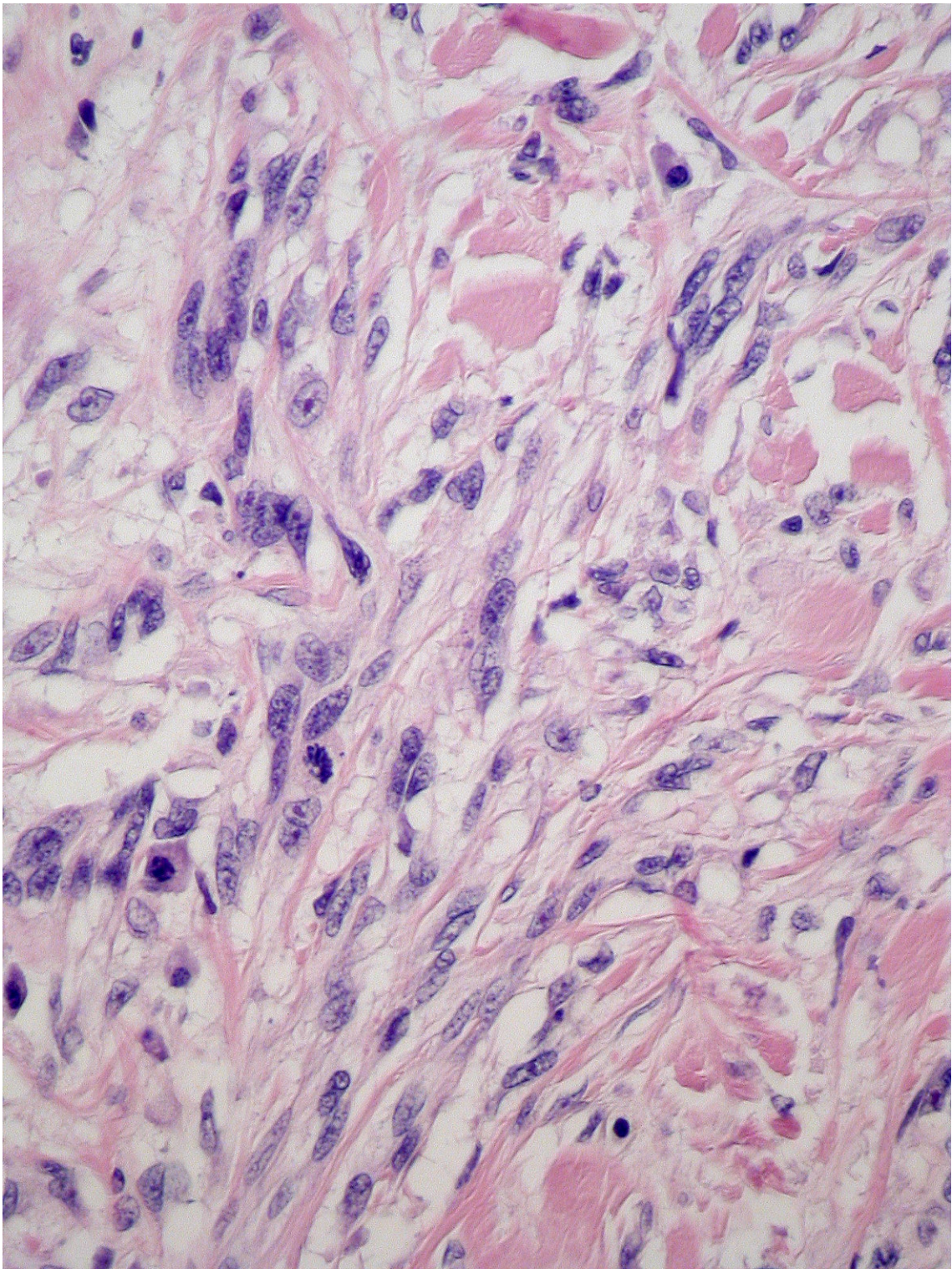

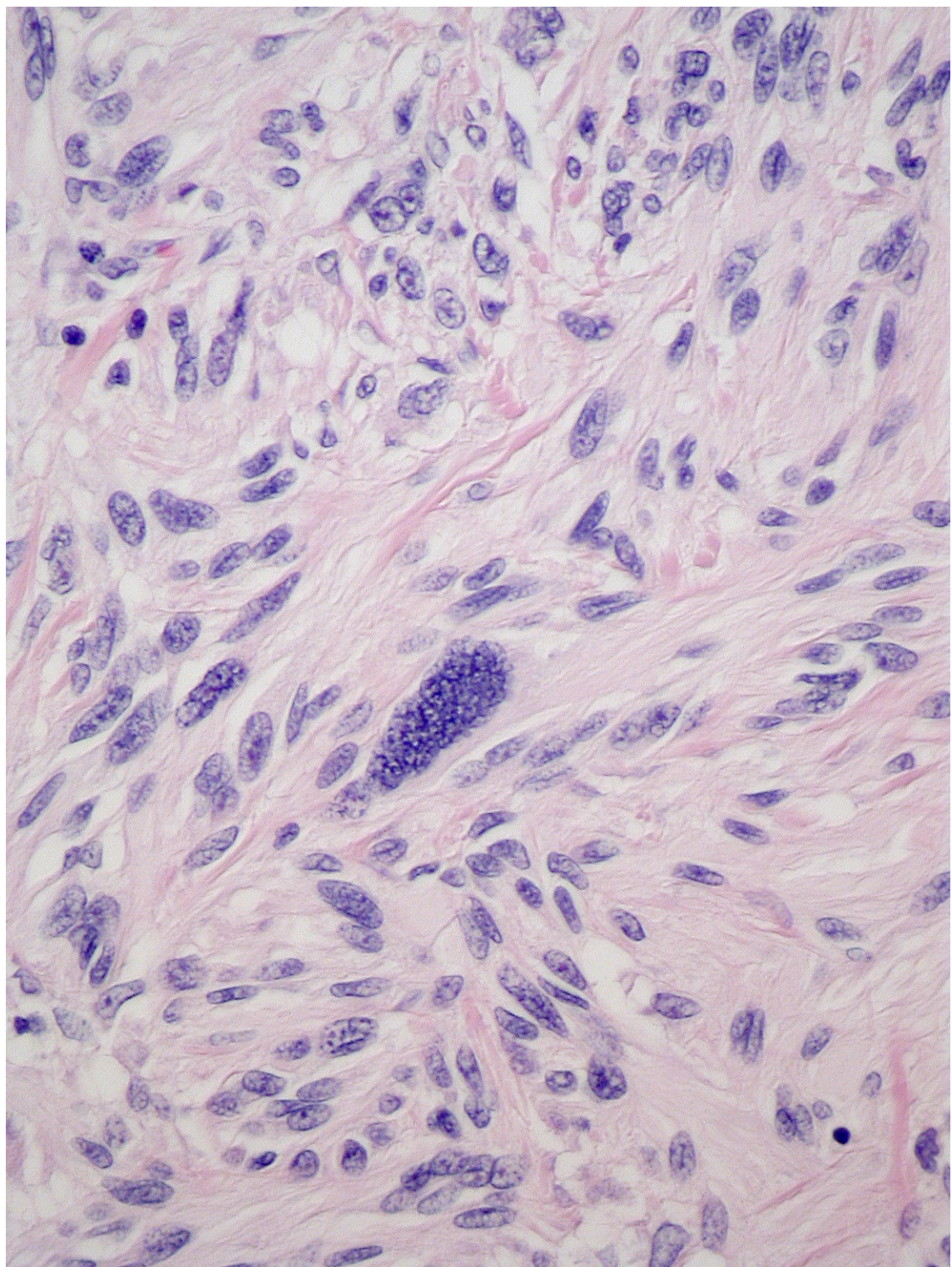

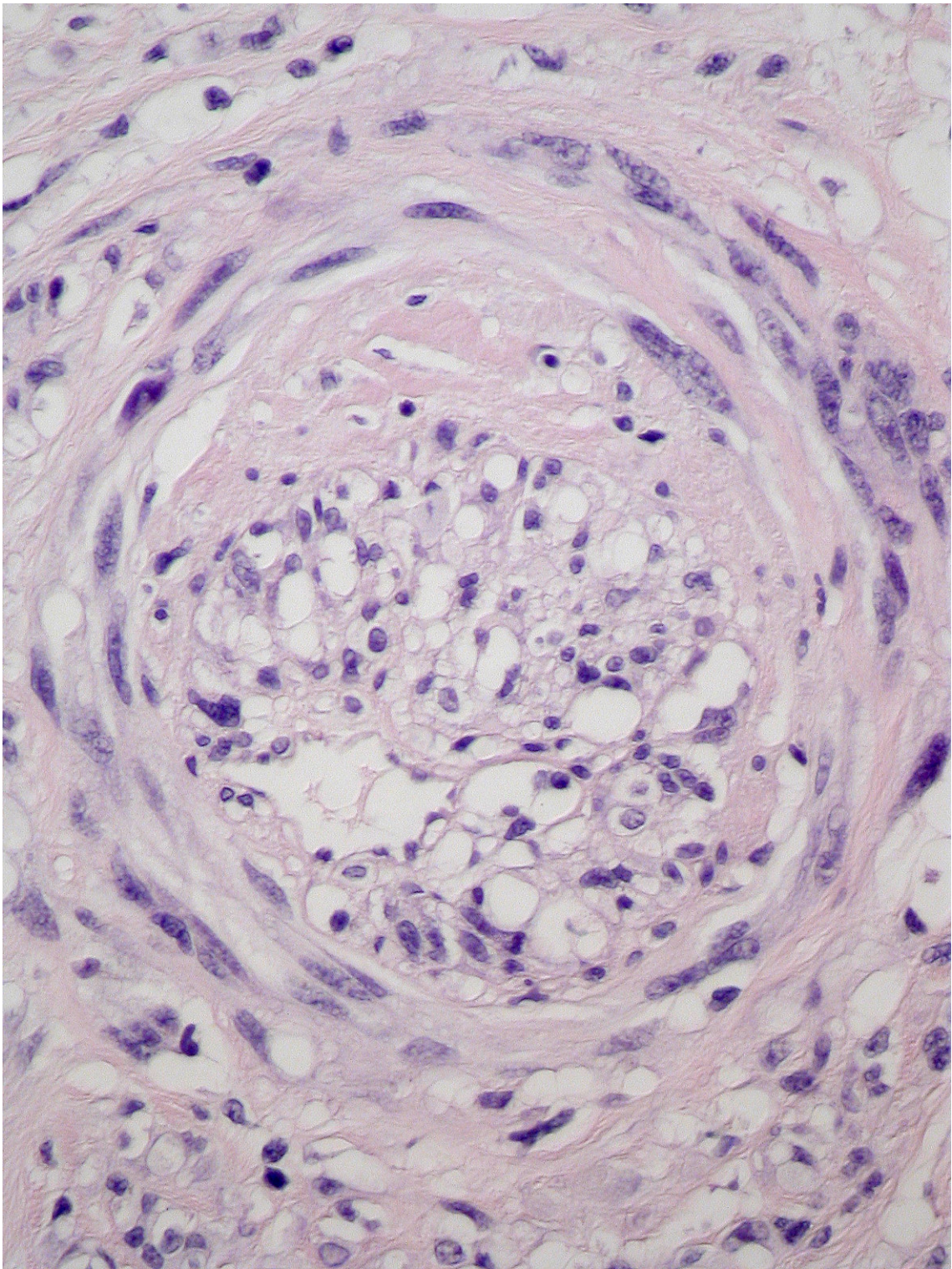

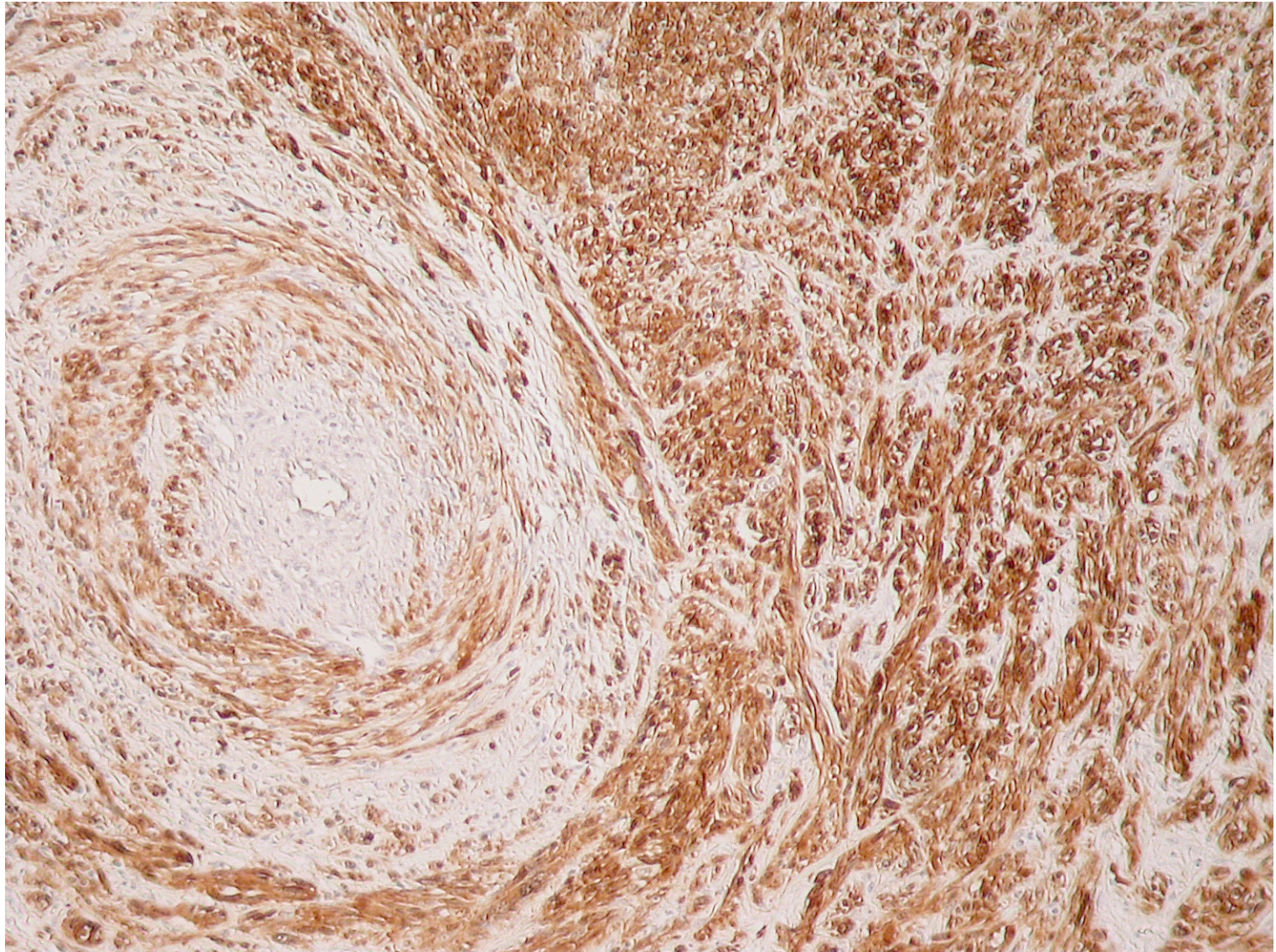

S100



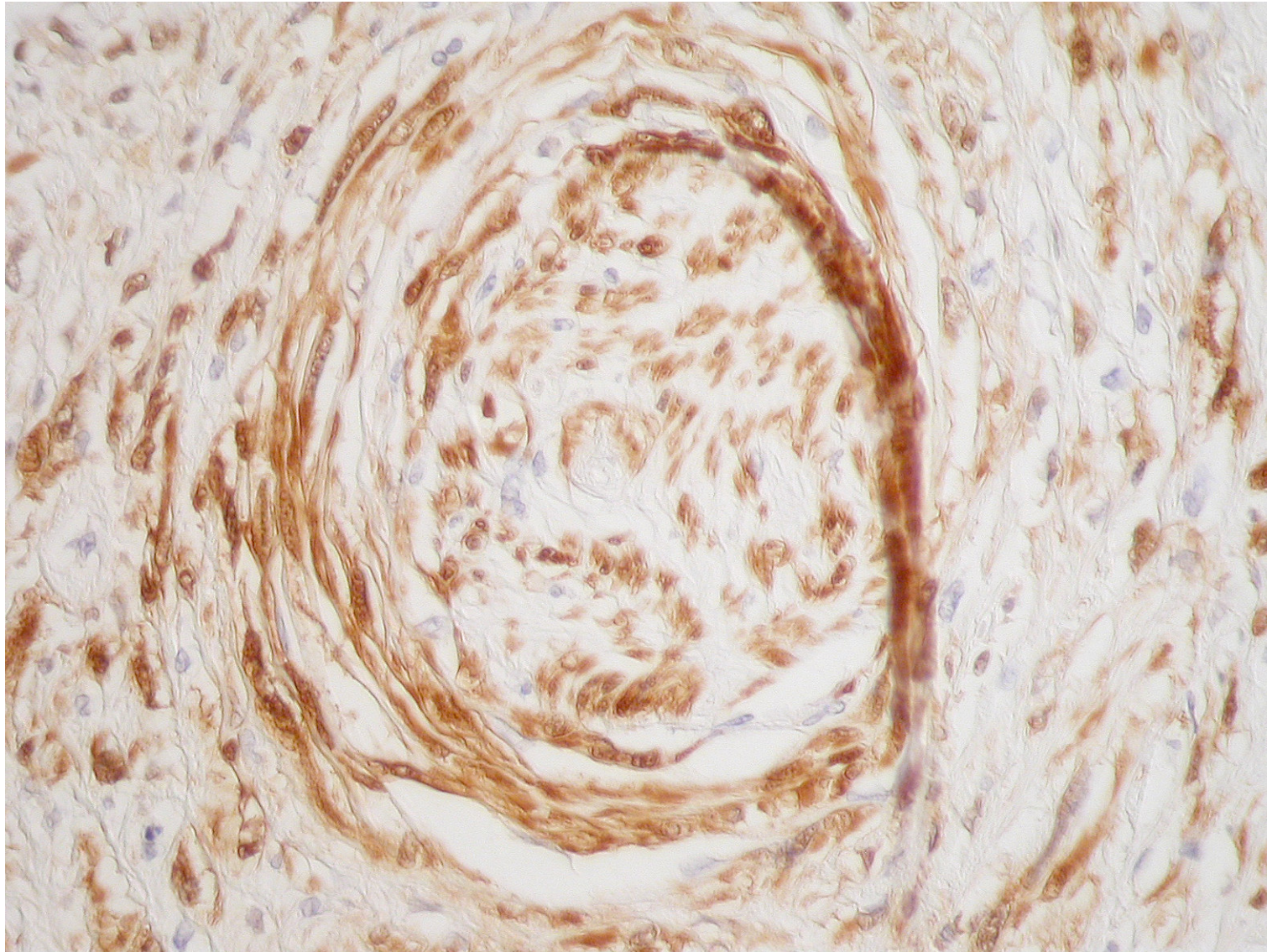

S100



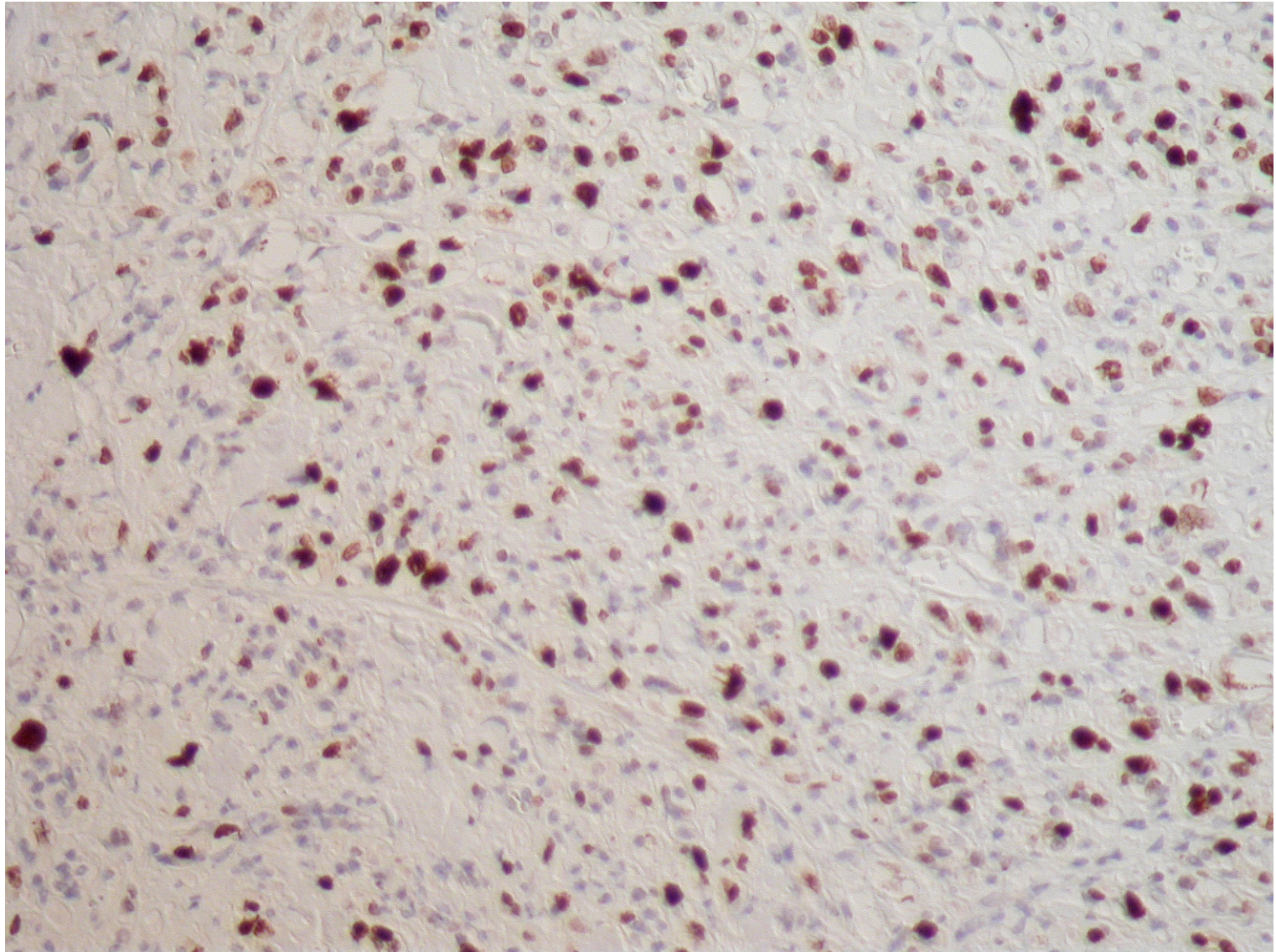

Ki67